Review

Lumen-apposing metal stents for pancreatic fluid collection drainage: a review of current

Pavić Tajana, Kralj Dominik, Hrabar Davor

Division of Gastroenterology and Hepatology, University Hospital Center "Sestre milosrdnice", Zagreb, Croatia

outcomes

Biomedicine and Surgery

ABSTRACT

Local complications of acute pancreatitis in the form of pancreatic fluid collections are a source of substantial morbidity and mortality demanding a multidisciplinary expert approach. The use of minimally invasive methods in this setting has been associated with shortened hospital stays, decreased costs and improved outcomes. In addition, endoscopically performed necrosectomy has been used to facilitate drainage but was limited due to the lack of dedicated equipment and was performed in rare expert centers. Recently developed lumen-apposing metal stents were designed to overcome the shortcomings of previously used methods. Their diameter and biphalanged design prevents migration, facilitates drainage, and permits repeated endoscope entry into the necrotic cavity to perform direct necrosectomy. Recent reports on larger series of patients laud their technical and clinical success rate with relatively low adverse event occurrence considering the invasiveness of the procedure and the population of patients involved. The uptake of endoscopically performed drainage can be attributed to the increasing use of lumen-apposing metal stents as evident by the number reports published in recent years. Growing experience and future studies should lead to evidence based guidelines and refinement of these methods.

KEYWORDS: acute pancreatitis, lumen-apposing metal stent, pseudocyst, walled-off necrosis, direct endoscopic necrosectomy

Correspondence to: Pavić Tajana, MD, PhD, Division of Gastroenterology and Hepatology, University Hospital Center Sestre milosrdnice, HR-10000 Zagreb, Croatia, e-mail: tajana.pavic@gmail.com

Date received: May 2nd 2017 Date accepted: June 7th 2017

INTRODUCTION

Pancreatic fluid collections represent a heterogeneous group of local complications following acute pancreatitis that have substantial differences in their management. According to the revised Atlanta criteria PFCs arising from interstitial pancreatitis are termed acute peripancreatic fluid collections (APFC) and if they fail to resolve in the first four weeks they are considered pseudocysts (PC). On the other hand, the sequelae of necrotizing pancreatitis are called acute necrotic collections (ANC) and contain both solid and liquid parts. ANCs persisting for four weeks and longer induce the formation of an inflammatory wall and turn into an encapsulated collection of necrotic material called a walled-off necrosis (WON) (1). Sterile ANCs rarely require intervention early in the course of disease, and in the later phase only in the presence of debilitating symptoms such as abdominal pain and/or significant mechanical gastric or biliary obstruction. Asymptomatic WON does not require intervention, regardless of size, while symptomatic WON generally requires intervention late in the course (>4 weeks) if there is intractable pain, obstruction, or in the presence of infection which can drive mortality rates up to 30% (2). Pseudocysts are PFCs containing fluid without or with very little solid/necrotic material and drainage is indicated in case of symptomatic collection, gastric outlet or biliary obstruction, refractory abdominal pain, ongoing systemic illness, anorexia, weight loss lasting more than 8 weeks (3).

Over the years many different modalities have been utilized in the management of pseudocysts

DOI: 10.5281/zenodo.888981

This is an open access article under the CC BY-NC-ND license (http://creativecommons.org/licenses/by-nc-nd/4.0/).



89

and WON due to the variability in size and location of the collections as well as differences in local expertise. Endoscopic methods of intervention have become the mainstay of chronic PFC management, while surgery is used as an adjunctive treatment and in cases where an endoscopic approach is not deemed feasible. The superiority of endoscopic

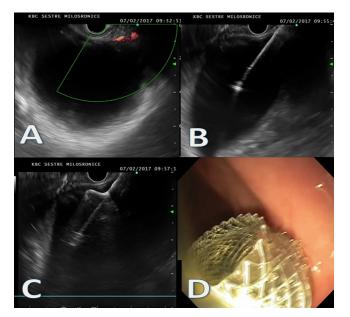

Figure 1. Technique of EUS guided drainage of pancreatic fluid collection and lumen-apposing metal stents (LAMS) placement. A) EUS evaluation of pancreatic fluid collection. B) Puncture of the collection with 22 G fine aspiration needle for fluid evaluation. C) Placement of the LAMS (Hot Axios) under EUS-guidance; inner flange opened in the collection cavity. D) Endoscopic picture of the outer flange of the LAMS opened in the stomach.

and/or minimally invasive methods over surgery for PFC drainage became more apparent after studies by Kumar et al. and Bakker et al. who showed that endoscopic drainage and necrosectomy in WON are associated with higher efficacy, shorter length of stay, and lower health care costs (4,5). Endoscopic methods are based on forming a fistulous channel between a collection and the gut lumen enabling drainage of fluid and/or necrotic material. Over the years plastic stent placement was commonly used for endoscopic drainage with good results for pseudocysts, but unsatisfactory for WON. Biliary and esophageal metal stents which offer the diameter needed to drain necrotic collections have been increasingly used but are prone to migration.



Figure 2. Lumen-apposing metal stents. A) Axios stent, B) Nagi stent

This has led to the development of several dedicated medical devices such as LAMS designed to offset migration and enable interventions.

LUMEN-APPOSING METAL STENTS

Lumen-apposing-stents have been designed to address the main issues arising from the use of nondedicated devices in attempts of endoscopic drainage. The diameter of biliary fully-covered self-expanding metal stents (FCSEMS) does not allow endoscope passage and the stent may migrate requiring surgical intervention (6). Novel LAMS solve this issue through a specific design described as "biphalanged", "saddleshaped" and "dumbbell" allowing mural anchoring on both the gut and collection wall. The diameter of up to 15 mm of the available LAMS permits direct endoscope passage enabling entry into a collection

 Table 1. Summary of recent studies using lumen-apposing metal stents (LAMS) in pancreatic fluid collections.

Study	Type of LAMS	n	Technical success (%)	Clinical success (%)	Adverse events (%)
Walter et al., 2015	AXIOS	61	98.0	93.0	9.0
Shah et al., 2015	AXIOS	33	91.0	93.0	15.2
Chandran et al., 2015	NAGI	47	98.0	76.6	20.4
Siddiqui et al., 2016	AXIOS	82	97.5	94.0	9.8
Sharaiha et al., 2016	AXIOS	124	100.0	86.3	11.3
Rinninella et al., 2015	Hot AXIOS	93	98.9	95.2	5.0
Lakhtakia et al., 2016	NAGI	205	99.0	96.5	3.9
Vazquez-Sequeiros et al., 2016	AXIOS	211	97.0	94.0	21.0

© Authors and Biomedicine and Surgery. All rights reserved.

www.biomedsurg.com

to perform debridement or necrosectomy. The silicone membrane covering the stents minimizes ingrowth and allows for easier removal. The delivery method is also one of the key features of these novel stents allowing for, depending on the model, a streamlined placement thereby significantly decreasing the intervention duration (Figure 1) (7). The first novel metal stent appearing on the market was Axios (Xlumena, Mountain View, CA, United States) (Figure 2A) with an increasing number of other manufacturers contributing to the selection including the Nagi stent (Taewoong Medical Co, Ilsan, South Korea) (Figure 2B), Niti-S SPAXUS stent (TaeWoong Medical Co., Ltd., Ilsan, South Korea), Aixstent (LeufenMedical, Aachen, Germany) and the Hanarostent BCF (M.I. Tech. Co., Inc., Seoul, South Korea).

TECHNICAL AND TREATMENT SUCCESS

Multiple recent studies with LAMS have demonstrated excellent technical rates regarding success of stent deployment as well as a more than satisfying clinical efficacy. Results are summarized in Table 1 (8–15).

PCs can be managed with both surgical and endoscopic methods of cystogastrostomy and with equal efficacy as shown by Varadarajulu et al, but with lower costs and shorter hospital stay in the endoscopic group (16). LAMS were first used for PC drainage in a pilot study by Itoi et al. (17) with excellent clinical and technical success. Bang et al have shown in an earlier study an overall treatment success of up to 94.3% in draining PCs with plastic pigtail stents, and have found no differences between LAMS and plastic stents in PC drainage regarding technical and treatment success other than placement procedure length. They raised the question of the justification of three-fold higher costs associated with the use of novel metal stents compared to plastic stents in PC drainage (7,18).

In the management of WON, endoscopic drainage is the preferred method compared to surgery (4,5). The optimal modality of achieving endoscopic drainage and subsequent management is still a matter of great debate. The advent of dedicated large diameter LAMS designed to prevent migration and enable endoscopic necrosectomy has led to an increased number of WON drainage procedures performed, as evident by the growing number of recent publications. In a recent retrospective multicentre case series of 124 patients with WON, technical and clinical success of 100% and 86.3% respectively was reported. Concomitant therapy included nasocystic irrigation and hydrogen peroxide-assisted necrosectomy. The median number of interventions performed was 2, while complete resolution of WON was achieved in 34 patients in a single session. Clinical success was associated with a larger stent diameter (15 mm) and removal after resolution was 100% successful in all patients (12). A recent retrospective cohort study involved 313 patients with symptomatic WON in whom drainage procedures were performed using plastic stents (n=106), FCSEMS (n=121) and LAMS (n=86). Fifty-nine patients had placement of a nasocystic catheter for performing lavage with saline and direct endoscopic necrosectomy (DEN) was performed significantly more often in the LAMS group. On 6-month follow-up complete resolution of WON was lowest in the plastic stent group (81%), with 95% and 90% resolution rate in FCSEMS and LAMS group respectively. A significantly lower number of procedures were required to achieve WON resolution in the LAMS group. The authors conclude that, in the case of WON, the higher price of LAMS is compensated by its increase in efficacy compared to plastic and FCSEMS (11).

DIRECT ENDOSCOPIC NECROSECTOMY

The natural history of WON which evolves from acutely formed necrotic tissue being encapsulated and "walled-off" over a substantial period of time dictates its challenging management. The debris and necrotic material inside a WON can easily become infected leading to increased morbidity and mortality (19). Endoscopic drainage of symptomatic and/or infected WON is the method of choice in such cases and is often combined with DEN. The safety and efficacy of DEN has been established in multiple studies (20–22). DEN involves lavage of the cavity with either saline or hydrogen-peroxide and extraction of necrotic debris under direct vision using available non-dedicated accessories like snares and baskets (Figure 3). The sessions are usually repeated multiple times according to the discretion of the endoscopists. The introduction of LAMS with a larger diameter and anti-migratory design has allowed endoscopist to perform more aggressive necrosectomy and easier access for repeated sessions. Currently, however, there are more unanswered questions in DEN then there are answers. The concept of DEN raises a concern of super infection due to the aggressive nature of the intervention per se. The indication and timing for performing necrosectomy are still not firmly established with some advocating a more conservative approach. Stecher et al. described in

a recent letter cases of diffuse late bleeding from necrotic cavities (WON) that were previously mechanically almost completely emptied of necrotic debris raising the issue of how thorough DEN should be (23). Gornals et al. published results from a series of 12 patients with WON who had multiple endoscopic necrosectomies performed after LAMS placement. They reported a 100% clinical success rate with a serious AE rate of 16.6% including bleeding and infection (24). Lakhtakia et al. have shown in a recent study that using an endoscopic "step-up" approach to WON drainage involving naso-cystic catheter drainage and stent de-clogging could help avoid DEN in a majority of cases (14).

ADVERSE EVENTS

With an increasing number of endoscopists adopting the use of LAMS for endoscopic drainage and necrosectomy there is a growing body of experience with AE associated with these procedures. So far infections, stent migration/occlusion, buried stent, perforation and bleeding have been reported. Since the rates of AE associated with surgery of necrotic collections rise up to 72%, a less invasive approach should always take priority (25,26). Reports of bleeding associated with LAMS pertain to acute bleeding during the stent placement and delayed bleeding which may occur weeks after the initial placement due to different causes. In a recent letter by Stecher et al. who treated 46 patients with LAMS for infected WON, bleeding complications occurred in 8 patients (17.4%) of which two died. Three cases of bleeding occurred within 24 hours and were presumably caused by injury of gastric veins due to balloon dilation of the access route and were managed conservatively. On the other hand, delayed bleeding into the necrotic cavity occurred up to 5 weeks after LAMS placement in 11% of all LAMS treated patients and was treated by angiographic intervention of the left gastric artery (23). Several reports of bleeding due to LAMS associated pseudoaneurysm formation as well as stents eroding into the collapsing wall of a necrotic cavity have been published and should be stressed (27). Migration may occur during DEN procedures, spontaneously or due to improper deployment, with rates in larger series ranging from 0% to 19% (11,28). Buried stents referring to the overgrowth of gastric or intestinal mucosa over the terminal end of LAMS have been reported in up to 17% in one series (29). Perforation with subsequent peritonitis due to LAMS maldeployment has also been reported (11). Stent occlusion by necrotic debris or food and resulting impaired drainage is expected

to occur but rarely reported (30).

CONCLUSION

The development of LAMS accompanies the evolution in management of PFCs, transitioning from complication-ridden surgeries with poor outcomes to successful minimally invasive percutaneous and endoscopic methods with low AE rates. The benefits of this approach for this challenging group of patients are increasingly recognized by teams of clinicians, endoscopists, surgeons, radiologists and other specialties involved their care. Even though enviable technical and treatment success has been observed in recent large series of patients, many questions are left lingering. Professional exchange of experience in this demanding field should be readily encouraged as minute details noted during the care for these patients, but not mentioned in published papers, may mean all the difference. The management of these patients requires a multidisciplinary team versed not only in endoscopy, but also experienced in demanding clinical scenarios for which available literature is still scarce. As noted by Adler and Siddiqui, results of future studies should attempt to give guidance on the type of LAMS to be used, timing and need for necrosectomy as well as timing of its removal (31).

REFERENCES

- Banks PA, Bollen TL, Dervenis C, Gooszen HG, Johnson CD, Sarr MG, Tsiotos GG, Vege SS, Acute Pancreatitis Classification Working Group. Classification of acute pancreatitis--2012: revision of the Atlanta classification and definitions by international consensus. Gut. 2013; 62(1): 102–111. doi: 10.1136/ gutjnl-2012-302779.
- Freeman ML, Werner J, van Santvoort HC, Baron TH, Besselink MG, Windsor JA, Horvath KD, vanSonnenberg E, Bollen TL, Vege SS, International Multidisciplinary Panel of Speakers and Moderators. Interventions for necrotizing pancreatitis: summary of a multidisciplinary consensus conference. Pancreas. 2012; 41(8): 1176–1194. doi: 10.1097/ MPA.ob013e318269c660.
- 3. ASGE Standards of Practice Committee, Muthusamy VR, Chandrasekhara V, Acosta RD, Bruining DH, Chathadi KV, Eloubeidi MA, Faulx AL, Fonkalsrud L, Gurudu SR, Khashab MA, Kothari S, Lightdale JR, Pasha SF, Saltzman JR, Shaukat A, Wang A, Yang J, Cash BD, DeWitt JM. The role of endoscopy in the diagnosis and treatment of inflammatory pancreatic fluid collections. Gastrointest Endosc. 2016; 83(3): 481–488. doi: 10.1016/j.gie.2015.11.027.
- 4. Kumar N, Conwell DL, Thompson CC. Direct endoscopic necrosectomy versus step-up approach for walled-off pancreatic necrosis: comparison of clinical outcome and health care utilization. Pancreas. 2014; 43(8): 1334–1339. doi: 10.1097/MPA.00000000000213.
- Bakker OJ, van Santvoort HC, van Brunschot S, Geskus RB, Besselink MG, Bollen TL, van Eijck CH, Fockens P, Hazebroek EJ, Nijmeijer RM, Poley J-W, van Ramshorst B, Vleggaar FP, Boermeester MA, Gooszen HG, Weusten BL, Timmer R,

Dutch Pancreatitis Study Group. Endoscopic transgastric vs surgical necrosectomy for infected necrotizing pancreatitis: a randomized trial. JAMA. 2012; 307(10): 1053–1061. doi: 10.1001/ jama.2012.276.

- 6. Fabbri C, Luigiano C, Cennamo V, Polifemo AM, Barresi L, Jovine E, Traina M, D'Imperio N, Tarantino I. Endoscopic ultrasound-guided transmural drainage of infected pancreatic fluid collections with placement of covered self-expanding metal stents: a case series. Endoscopy. 2012; 44(4): 429–433. doi: 10.1055/s-0031-1291624.
- Bang JY, Hasan MK, Navaneethan U, Sutton B, Frandah W, Siddique S, Hawes RH, Varadarajulu S. Lumen-apposing metal stents for drainage of pancreatic fluid collections: When and for whom? Dig Endosc Off J Jpn Gastroenterol Endosc Soc. 2017; 29(1): 83–90. doi: 10.1111/den.12681.
- Walter D, Will U, Sanchez-Yague A, Brenke D, Hampe J, Wollny H, López-Jamar JME, Jechart G, Vilmann P, Gornals JB, Ullrich S, Fähndrich M, de Tejada AH, Junquera F, Gonzalez-Huix F, Siersema PD, Vleggaar FP. A novel lumen-apposing metal stent for endoscopic ultrasound-guided drainage of pancreatic fluid collections: a prospective cohort study. Endoscopy. 2015; 47(1): 63–67. doi: 10.1055/s-0034-1378113.
- 9. Shah RJ, Shah JN, Waxman I, Kowalski TE, Sanchez-Yague A, Nieto J, Brauer BC, Gaidhane M, Kahaleh M. Safety and efficacy of endoscopic ultrasound-guided drainage of pancreatic fluid collections with lumen-apposing covered self-expanding metal stents. Clin Gastroenterol Hepatol Off Clin Pract J Am Gastroenterol Assoc. 2015; 13(4): 747–752. doi: 10.1016/j.cgh.2014.09.047.
- 10. Chandran S, Efthymiou M, Kaffes A, Chen JW, Kwan V, Murray M, Williams D, Nguyen NQ, Tam W, Welch C, Chong A, Gupta S, Devereaux B, Tagkalidis P, Parker F, Vaughan R. Management of pancreatic collections with a novel endoscopically placed fully covered self-expandable metal stent: a national experience (with videos). Gastrointest Endosc. 2015; 81(1): 127–135. doi: 10.1016/j.gie.2014.06.025.
- Siddiqui AA, Adler DG, Nieto J, Shah JN, Binmoeller KF, Kane S, Yan L, Laique SN, Kowalski T, Loren DE, Taylor LJ, Munigala S, Bhat YM. EUS-guided drainage of peripancreatic fluid collections and necrosis by using a novel lumen-apposing stent: a large retrospective, multicenter U.S. experience (with videos). Gastrointest Endosc. 2016; 83(4): 699–707. doi: 10.1016/ j.gie.2015.10.020.
- 12. Sharaiha RZ, Tyberg A, Khashab MA, Kumta NA, Karia K, Nieto J, Siddiqui UD, Waxman I, Joshi V, Benias PC, Darwin P, DiMaio CJ, Mulder CJ, Friedland S, Forcione DG, Sejpal DV, Gonda TA, Gress FG, Gaidhane M, Koons A, DeFilippis EM, Salgado S, Weaver KR, Poneros JM, Sethi A, Ho S, Kumbhari V, Singh VK, Tieu AH, Parra V, Likhitsup A, Womeldorph C, Casey B, Jonnalagadda SS, Desai AP, Carr-Locke DL, Kahaleh M, Siddiqui AA. Endoscopic Therapy With Lumen-apposing Metal Stents Is Safe and Effective for Patients With Pancreatic Walled-off Necrosis. Clin Gastroenterol Hepatol Off Clin Pract J Am Gastroenterol Assoc. 2016; 14(12): 1797–1803. doi: 10.1016/j.cgh.2016.05.011.
- 13. Rinninella E, Kunda R, Dollhopf M, Sanchez-Yague A, Will U, Tarantino I, Gornals Soler J, Ullrich S, Meining A, Esteban JM, Enz T, Vanbiervliet G, Vleggaar F, Attili F, Larghi A. EUS-guided drainage of pancreatic fluid collections using a novel lumenapposing metal stent on an electrocautery-enhanced delivery system: a large retrospective study (with video). Gastrointest Endosc. 2015; 82(6): 1039–1046. doi: 10.1016/j.gie.2015.04.006.
- 14. Lakhtakia S, Basha J, Talukdar R, Gupta R, Nabi Z, Ramchandani M, Kumar BVN, Pal P, Kalpala R, Reddy PM, Pradeep R, Singh JR, Rao GV, Reddy DN. Endoscopic 'step-up approach' using a dedicated biflanged metal stent reduces the need for direct

necrosectomy in walled-off necrosis (with videos). Gastrointest Endosc. 2017; 85(6): 1243–1252. doi: 10.1016/j.gie.2016.10.037.

- 15. Vazquez-Sequeiros E, Baron TH, Pérez-Miranda M, Sánchez-Yagüe A, Gornals J, Gonzalez-Huix F, de la Serna C, Gonzalez Martin JA, Gimeno-Garcia AZ, Marra-Lopez C, Castellot A, Alberca F, Fernandez-Urien I, Aparicio JR, Legaz ML, Sendino O, Loras C, Subtil JC, Nerin J, Perez-Carreras M, Diaz-Tasende J, Perez G, Repiso A, Vilella A, Dolz C, Alvarez A, Rodriguez S, Esteban JM, Juzgado D, Albillos A, Spanish Group for FCSEMS in Pancreas Collections. Evaluation of the short- and long-term effectiveness and safety of fully covered self-expandable metal stents for drainage of pancreatic fluid collections: results of a Spanish nationwide registry. Gastrointest Endosc. 2016; 84(3): 450–457.e2. doi: 10.1016/j.gie.2016.02.044.
- Varadarajulu S, Bang JY, Sutton BS, Trevino JM, Christein JD, Wilcox CM. Equal efficacy of endoscopic and surgical cystogastrostomy for pancreatic pseudocyst drainage in a randomized trial. Gastroenterology. 2013; 145(3): 583–590.e1. doi: 10.1053/j.gastro.2013.05.046.
- 17. Itoi T, Binmoeller KF, Shah J, Sofuni A, Itokawa F, Kurihara T, Tsuchiya T, Ishii K, Tsuji S, Ikeuchi N, Moriyasu F. Clinical evaluation of a novel lumen-apposing metal stent for endosonography-guided pancreatic pseudocyst and gallbladder drainage (with videos). Gastrointest Endosc. 2012; 75(4): 870–876. doi: 10.1016/j.gie.2011.10.020.
- Bang JY, Wilcox CM, Trevino JM, Ramesh J, Hasan M, Hawes RH, Varadarajulu S. Relationship between stent characteristics and treatment outcomes in endoscopic transmural drainage of uncomplicated pancreatic pseudocysts. Surg Endosc. 2014; 28(10): 2877–2883. doi: 10.1007/s00464-014-3541-7.
- Petrov MS, Shanbhag S, Chakraborty M, Phillips ARJ, Windsor JA. Organ failure and infection of pancreatic necrosis as determinants of mortality in patients with acute pancreatitis. Gastroenterology. 2010; 139(3): 813–820. doi: 10.1053/ j.gastro.2010.06.010.
- 20. Gardner TB, Chahal P, Papachristou GI, Vege SS, Petersen BT, Gostout CJ, Topazian MD, Takahashi N, Sarr MG, Baron TH. A comparison of direct endoscopic necrosectomy with transmural endoscopic drainage for the treatment of walled-off pancreatic necrosis. Gastrointest Endosc. 2009; 69(6): 1085–1094. doi: 10.1016/j.gie.2008.06.061.
- Seifert H, Biermer M, Schmitt W, Jürgensen C, Will U, Gerlach R, Kreitmair C, Meining A, Wehrmann T, Rösch T. Transluminal endoscopic necrosectomy after acute pancreatitis: a multicentre study with long-term follow-up (the GEPARD Study). Gut. 2009; 58(9): 1260–1266. doi: 10.1136/ gut.2008.163733.
- 22. Yasuda I, Nakashima M, Iwai T, Isayama H, Itoi T, Hisai H, Inoue H, Kato H, Kanno A, Kubota K, Irisawa A, Igarashi H, Okabe Y, Kitano M, Kawakami H, Hayashi T, Mukai T, Sata N, Kida M, Shimosegawa T. Japanese multicenter experience of endoscopic necrosectomy for infected walled-off pancreatic necrosis: The JENIPaN study. Endoscopy. 2013; 45(8): 627–634. doi: 10.1055/s-0033-1344027.
- 23. Stecher SS, Simon P, Friesecke S, Glitsch A, Kühn JP, Lerch MM, Mayerle J. Delayed severe bleeding complications after treatment of pancreatic fluid collections with lumen-apposing metal stents. Gut. 2017; 66(10): 1871–1872. doi: 10.1136/gutjnl-2016-313562.
- 24. Gornals JB, Consiglieri CF, Busquets J, Salord S, de-la-Hera M, Secanella L, Redondo S, Pelaez N, Fabregat J. Endoscopic necrosectomy of walled-off pancreatic necrosis using a lumen-apposing metal stent and irrigation technique. Surg Endosc. 2016; 30(6): 2592–2602. doi: 10.1007/s00464-015-4505-2.
- 25. Parekh D. Laparoscopic-assisted pancreatic necrosectomy: A new surgical option for treatment of severe necrotizing

pancreatitis. Arch Surg Chic Ill 1960. 2006; 141(9): 895-902; discussion 902-903. doi: 10.1001/archsurg.141.9.895.

- Baron TH, Thaggard WG, Morgan DE, Stanley RJ. Endoscopic therapy for organized pancreatic necrosis. Gastroenterology. 1996; 111(3): 755–764. doi: 10.1053/gast.1996.v111.pm8780582.
- 27. Lang GD, Fritz C, Bhat T, Das KK, Murad FM, Early DS, Edmundowicz SA, Kushnir VM, Mullady DK. EUS-guided drainage of peripancreatic fluid collections with lumenapposing metal stents and plastic double-pigtail stents: comparison of efficacy and adverse event rates. Gastrointest Endosc. 2017. doi: 10.1016/j.gie.2017.06.029.
- 28. Mukai S, Itoi T, Sofuni A, Tsuchiya T, Gotoda T, Moriyasu F. Clinical evaluation of endoscopic ultrasonography-guided drainage using a novel flared-type biflanged metal stent for pancreatic fluid collection. Endosc Ultrasound. 2015; 4(2): 120–125. doi: 10.4103/2303-9027.156738.
- 29. Bang JY, Hasan M, Navaneethan U, Hawes R, Varadarajulu S. Lumen-apposing metal stents (LAMS) for pancreatic fluid collection (PFC) drainage: may not be business as usual. Gut. 2016. doi: 10.1136/gutjnl-2016-312812.
- 30. Capone P, Petrone MC, Dabizzi E, Mariani A, Arcidiacono PG. Endoscopic ultrasound-guided drainage of a pancreatic fluid collection using a novel lumen-apposing metal stent complicated by stent occlusion. Endoscopy. 2016; 48 Suppl 1: E203. doi: 10.1055/s-0042-108572.
- Adler DG, Siddiqui AA. Nobody really knows how to perform endoscopic necrosectomy. Endosc Ultrasound. 2017; 6(3): 147– 148. doi: 10.4103/2303-9027.208178.